

PEDIATRIC DENTISTRY (PDI)

DEVELOPMENTAL STUDY MODEL



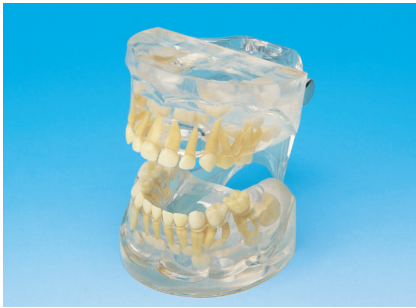

PE-PDI001 (Age 3)

■ Features

- Transparent model demonstrating primary and permanent dentition in a correct eruption pattern
- Simulates a 3-year-old dentition
- Growth condition is easily visible from any direction/angle

● Purpose

- Demonstration with x-ray pictures enables effective education of brushing for primary dentition.

DEVELOPMENTAL STUDY MODEL



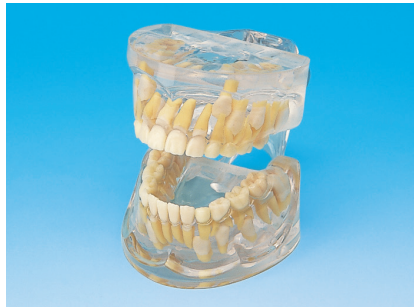

PE-PDI002 (Age 9)

■ Features

- Transparent model demonstrating permanent and primary dentition in a correct eruption pattern
- Simulates a 9-year-old dentition
- Growth condition is easily visible from any direction/angle

● Purpose

- Brushing education for mixed dentition
- Ideal for education with the combined use of x-ray pictures

DEVELOPMENTAL STUDY MODEL



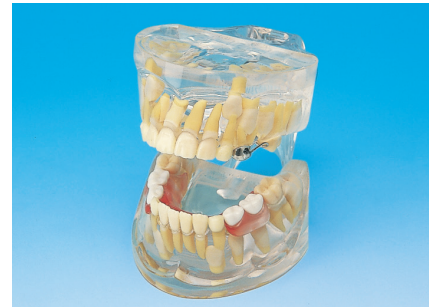

PE-PDI003 (Age 12)

■ Features

- 12-year-old dentition model demonstrating pre-eruption permanent teeth condition
- Crown & loop and pedo denture are attached for space maintenance to prevent premature tooth loss

● Purpose

- For explaining procedures taken after early loss of deciduous molar tooth
- Demonstration with x-ray pictures enables effective brushing education for mixed dentition

DEVELOPMENTAL STUDY MODEL



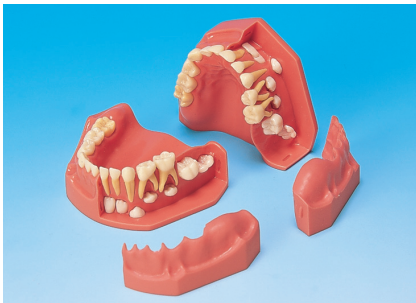

PE-PDI004 (Age 3&6)

■ Features

- Demonstrates a 6-year-old dentition on the right quadrant and a 3-year-old dentition on the left quadrant
- Removable pink silicone gingiva exposes the normal teeth development condition underneath

● Purpose

- Brushing education for 6-year-old molars
- Demonstration with x-ray pictures enables effective brushing education for mixed dentition

DEVELOPMENTAL STUDY MODEL



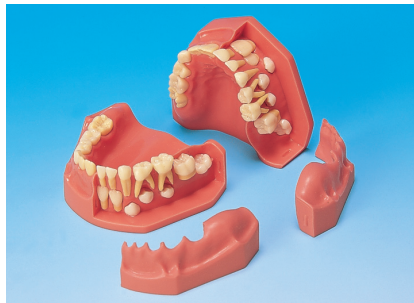

PE-PDI005 (Age 5&9)

■ Features

- Demonstrates a 9-year-old dentition on the right quadrant and a 5-year-old dentition on the left quadrant
- Removable pink silicone gingiva exposes the normal teeth development condition underneath

● Purpose

- Brushing education for 9-year-old molars
- Demonstration with x-ray pictures enables effective brushing education for mixed dentition

DEVELOPMENTAL STUDY MODEL



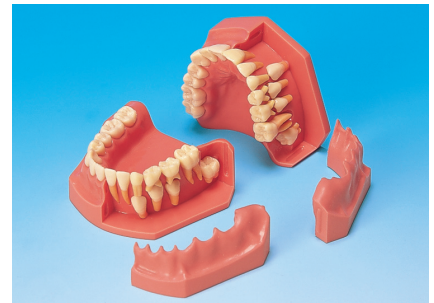

PE-PDI006 (Age 9&12)

■ Features

- Demonstrates a 12-year-old dentition on the right quadrant and a 9-year-old dentition on the left quadrant
- Removable pink silicone gingiva exposes the normal teeth development condition underneath

● Purpose

- Demonstration with x-ray pictures enables effective brushing education for mixed dentition